

























Long Lesion (70mm) With 4-Year Angiographic Follow-Up

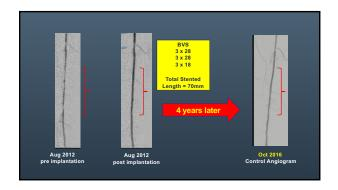

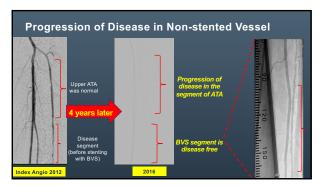

7-Year Angiographic Follow-Up for CTO

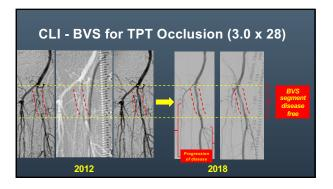

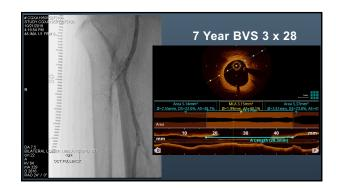

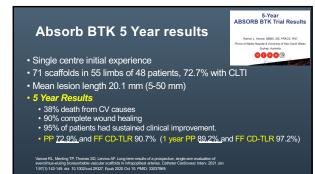

## **Summary**

- BTK lesions are associated with recoil, high restenosis and high reintervention when treated with standard POBA
  Combined experience with over 300 lesions now shows a viable Scaffold with Drug elution for reliable lumen gain and consistent drug elution, with experience up to 5 years
- BRS and other DES should be considered standard tools in the BTK armamentarium