

Disclosures

- · Boston Scientific
- Medtronic vascular
- · Neptune Medical

Northwell Health





Our Case

66-year-old female with uncontrolled htn, intermediate-high-rick PF

- HR 126 bpm, BP 100/48 , RR 31, O2 sat 89% on RA, 94% on 3L NC
- HsTrop: 175 (elevated), BNP 2500 (elevated)
- CT shows large, bilateral PE; RV/LV 1.4
- $\bullet\,$ TTE shows large and hypercontractile RV. TAPSE 10 mm.
- Safely started on heparin gtt.
- Has-Bled score 2.

Northwell Health

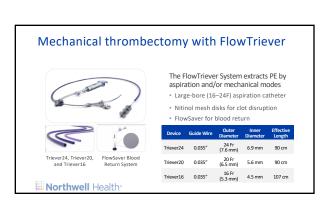

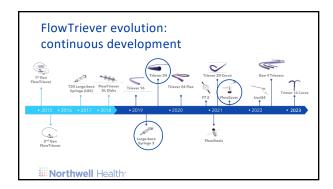

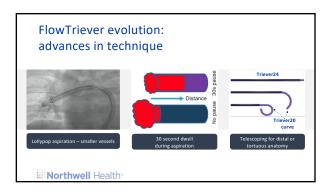

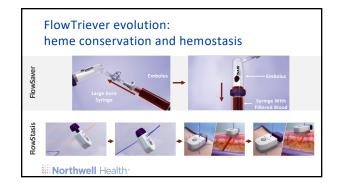



FLASH Registry outcomes summarize the advantages of large-bore thrombectomy with FlowTriever

• Safe PE intervention without the need for lytics

• 1.8% MAE rate at 48 hours

• 0 device-raited deaths

• 1.0% all-cuse mortality at 30 days

• Effective treatment with immediate hemodynamic improvements

• 7.6 mm8g mean mPAP change

• 12 hom mean decrease in heart rate

• 19% increase in 10 for patients in cardiogenic shock at baseline

• Minimum hospital resource utilization

• 62.6% of patients had no overnight KU stay

• 2.4% of patients had no overnight KU stay

• 2.4% of patients had no overnight KU stay

• Median 3 hospital overnights post procedure







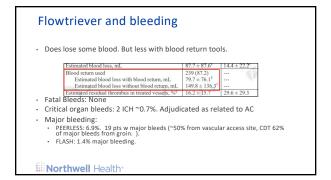

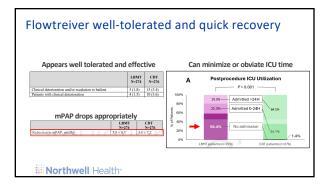

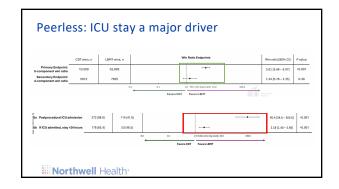

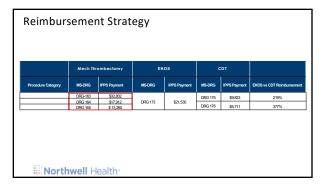

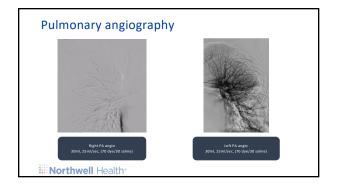

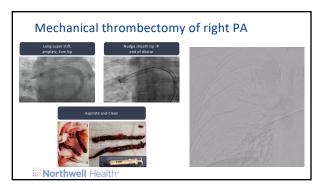

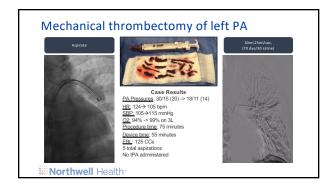



Thank You Staten Island University Hospital Northwell Health: