VANDERBILT VUNIVERSITY

VALUE OF SHOCKWAVE INTRAVASCULAR
LITHOTRIPSY FOR CALCIFIED AORTOILIAC OCCLUSIVE
DISEASE TREATMENT AND FOR FACILITATING LARGE
BORE ACCESS WITH CARROWED CALCIFIED ILIAC
ARTERIES

Daniel Clair Chair, Department of Vascular Surgery Vanderbilt University Medical Center VANDERBILT V UNIVERSITY

MEDICAL CENTER

CONFLICTS

 Consultant: BSCI, Perdix, Inari/LimFlow, Elastimed, Medtronic, Shockwave, Caeli Med, BD

VANDERBILT V UNIVERSITY
MEDICAL CENTER

CALCIFIED ILIAC ARTERY DISEASE

- Plaque
 - Bulky
 - Calcified
 - Eccentric
 - Often involves bifurcation
- Often associated with common femoral and infrainguinal disease

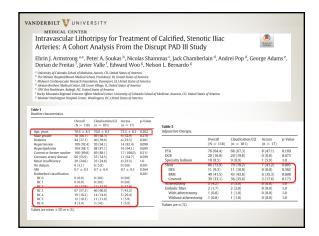



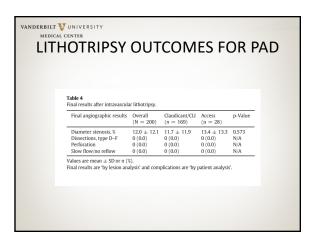

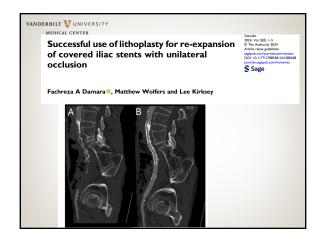

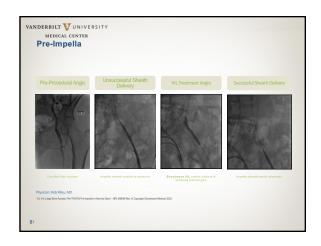



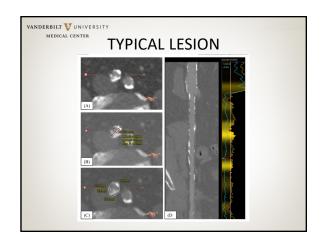





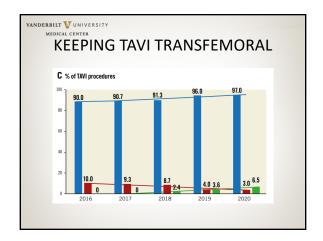

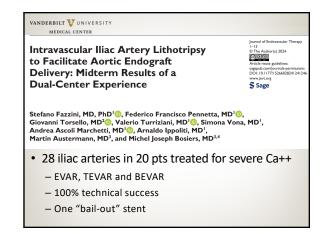

VANDERBILT WUNIVERSITY MEDICAL CENTER CONCLUSION

- Iliac artery disease tends to be tremendously calcified
 - Makes treating symptomatic patients challenging
 - Makes delivering large caliber devices challenging
- Intravascular lithotripsy enables complete stent expansion in treating PAD
- Device delivery enabled with calcium fracture achieved with intravascular lithotripsy
- Complication rates are low and improvement in iliac artery flow significant